The detention depicted below represents animals 30 months of age or older.

First set permanent incisors



Erupted third permanent incisor, top of tooth above gum line, animal 30 months of age.



Four permanent incisor, (with top corners of the second set above the gum line), animal 30 months of age or older.

Age 72 months, medial incisors showing wear and leveled tops.

Erupting forth permanent incisor.



Erupted third permanent incisor (with top corners of the tooth above the gum line), animal 30 months of age or older.

Full set of permanent incisors, animal over 48 months of age.



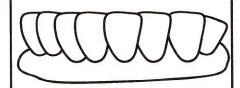

Age 120 months or older, permanent incisors showing wear and space between the teeth.

